



Rosai-Dorfman disease of the oral cavity

Abir Charfeddine^{1,2} , Mounir Omami^{1,2} , Marwa Garma^{1,2} , Ahlem Bellalah³ , Sameh Sioud¹ , Jamil Selmi^{1,2}

How to cite: Charfeddine A, Omami M, Garma M, Bellalah A, Sioud S, Selmi J. Rosai-Dorfman disease of the oral cavity. Autops Case Rep [Internet]. 2023;13:e2023463. https://doi.org/10.4322/acr.2023.463

ABSTRACT

First described by J Rosai and R F Dorfman in 1969, Rosai-Dorfman disease (RDD) is a benign, self-limiting histiocytosis of unknown etiology. It is usually seen in the first two decades of life. The most frequent clinical presentation is painless, bilateral cervical lymphadenopathy accompanied by fever, weight loss, and an elevated ESR. However, RDD without nodal involvement is extremely rare, and the most common extranodal location is the head and neck region, mainly affecting the nasal cavity, pharynx, and paranasal sinuses. Oral location of RDD is occasional; according to our knowledge, only 17 cases of oral Rosai-Dorfman disease without lymph node involvement have been found in the literature. Because of the rarity of these isolated oral presentations, the clinical and radiological aspects need to be more studied. This article aims to present a rare case of oral Rosai-Dorfman disease without nodal involvement, detail the clinical and radiological signs, and the treatment strategy used in our patient.

Keywords

Emperipolesis; Histiocytosis, Sinus; Lymph Nodes; Maxilla.

INTRODUCTION

Rosai–Dorfman disease (RDD), also known as sinus histiocytosis with massive lymphadenopathy, is a rare histiocytic disorder with unknown etiology that was first described by Destombes in 1965 and later by Juan Rosai and Ronald F. Dorfman in 1969. Previously, this entity was classified by the Working Group of the Histiocyte Society of 1987 as a non-Langerhans cell (LC) histiocytosis. RDD is part of the "R group" of histiocytoses, which includes familial RDD, sporadic RDD, and other

miscellaneous non-cutaneous, non-Langerhans cell histiocytosis.¹ The disease is rare, with an estimated prevalence of 1 in 200,000. The extranodal disease is present in 20% to 25% of cases.² Although signs and symptoms vary according to the site of occurrence, the most common clinical presentation of RDD is painless, bilateral cervical lymphadenopathy accompanied by fever, elevated erythrocyte sedimentation rate, weight loss, rhinorrhea, and occasionally hepatosplenomegaly.²

³Fattouma Bourguiba University Hospital, Anatomical Pathology and Cytology Department, Monastir, Tunisia



¹University Clinic of Dental Medicine, Oral Surgery Department, Oral Medicine, Monastir, Tunisia

²University of Monastir, Faculty of Dental Medicine, Oral Health and Oro-Facial Rehabilitation Laboratory, Monastir, Tunisia

The extranodal presentation, without nodal involvement, has been reported with a predilection for the head and neck region. The main characteristic of this disorder is the intrasinusal proliferation of benign S-100-positive histiocytes, demonstrating inflammatory cells' emperipolesis.² Various forms of treatment are suggested, ranging from local steroids to surgical excision. Long-term follow-up is advised because of the possible relapse and protracted course, associated complications such as major organ involvement, especially the kidney, which is associated with a poor prognosis or underlying immunologic abnormalities.³⁻⁷

We report a case of a male patient who presented Rosai–Dorfman disease in the oral cavity without any affection of lymph nodes. The clinical, histological, etiological, and treatment characteristics will be discussed in conjunction with a literature review. This image extended from the mesial side of 12 to the distal side of 21, measuring 21.7 mm horizontally. The trabecular bone surrounding 11 and 21 has been destroyed, giving the appearance of floating teeth. For the soft tissues, The CT scan showed thickening of the upper lip muscles extending from the right canine to the distal side of the left central incisor.

A gingival biopsy was performed, and the histology showed a nodular formation among the chorion with a high cell density of lymphocytes, plasma cells, eosinophilic polymorphonuclears, and especially by macrophages with abundant eosinophilic cytoplasm. These macrophages were often clustered and showed numerous images of emperipolesis (lymphocytes and some plasma cells, intact in vacuoles in the wide cytoplasm of histiocytes).

CASE REPORT

A 42-year-old male patient without medical and surgical history consulted the Department of Oral Medicine and Surgery of the dental clinic for a gingival swelling in the anterior maxilla over the last 2 months.

The patient denied using tobacco, alcohol, or medication, as well as local pain. The extra-oral examination revealed an upper lip swelling. In contrast, the intra-oral examination showed a non-tender single polylobed nodule, sessile, of 3 cm in diameter, covered with a bluish mucosa, purplish in places, firm in consistency, located in the anterior maxillary region extending to the vestibule (Figure 1).

The dental examination showed mobility of the upper central incisors, and the vitality test of the left upper central incisor was negative. The retro alveolar radiological examination showed a desmodontal enlargement of the upper central incisors without any other signs of bone lysis. The panoramic X-ray demonstrated no specific lesion in this area (Figure 2).

However, the computerized tomography (CT) scan showed mitted osteolysis, improperly limited, affecting the cancellous bone as well as the vestibular cortical bone in the anterosuperior region, and destruction of the floor of the nasal cavity in some sites, with the extension of the lesion towards the incisive foramen.

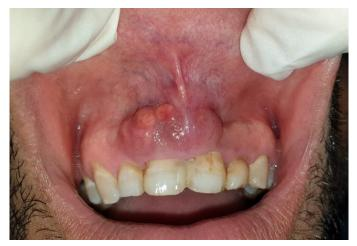

Figure 1. Intra oral examination. Note a polylobed, sessile nodular lesion, 3 cm long in the medio-distal direction, covered by a bluish mucosa, and purplish in places.

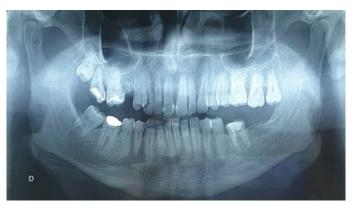

Figure 2. Panoramic X-ray: shows an apparent, poorly-defined anterosuperior opacity in the anterior maxilla.

The surface squamous epithelium was normal. Immunohistochemical examination shows an intense and diffuse marking of macrophages by S100. (Figures 3, 4A, and 4B).

Other complementary examinations, such as abdominal and chest X-ray and scintigraphy, was performed, and they did not reveal any other lesion. The complete blood count showed leukocytosis. The treatment consisted of administering an intra-lesional corticoid injection every 15 days for 2 months and a systemic corticosteroid. The clinical follow-up showed an important reduction of the lesion and lip swelling (Figures 5A, 5B, and 5C)

Then, surgical excision was performed, with the extraction of the two maxillary central incisors, considering the mobility and the aspect of floating teeth (Figures 6A and 6B).

A follow-up every 6 months for 2 years has been carried out until today, and the patient has no sign of recurrence. (Figures 7A, and 7B).

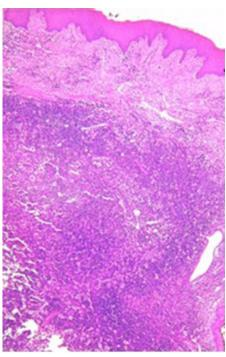

Figure 3. Photomicrograph of the biopsy – Gingival chorion with a dense inflammatory infiltrate rich in macrophages (H&E, 100X).

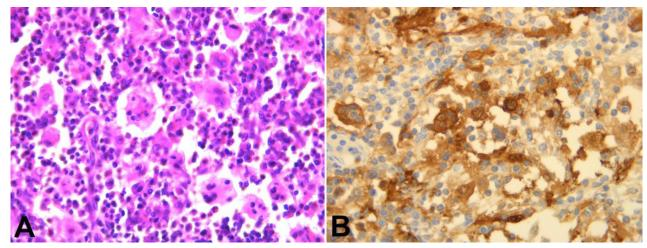

Figure 4. Photomicrograph of the biopsy **A** - Emperipolesis images (H&E, 400X); **B** - Intense and diffuse staining of macrophages by S100, (400X).

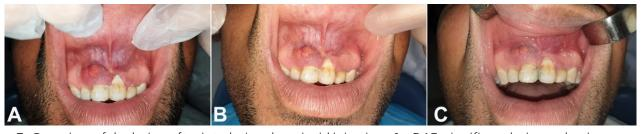

Figure 5. Gros view of the lesion after intralesional corticoid injection: **A** - D15, significant lesion reduction, especially at the vestibule floor; **B** - D30, decrease in gingival mass and labial swelling; **C** -D45.

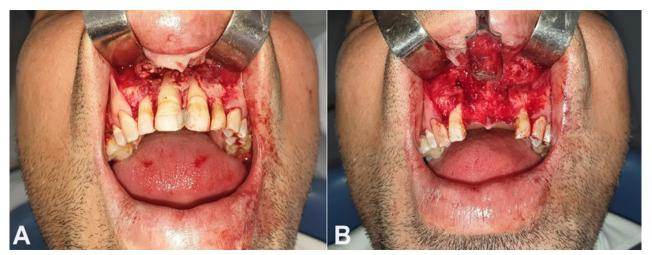

Figure 6. Gross view of the lesion's surgical removal. **A** - lack of vestibular cortical bone after flap detachment; **B** - extraction of the two central incisors and total enucleation of the lesion.

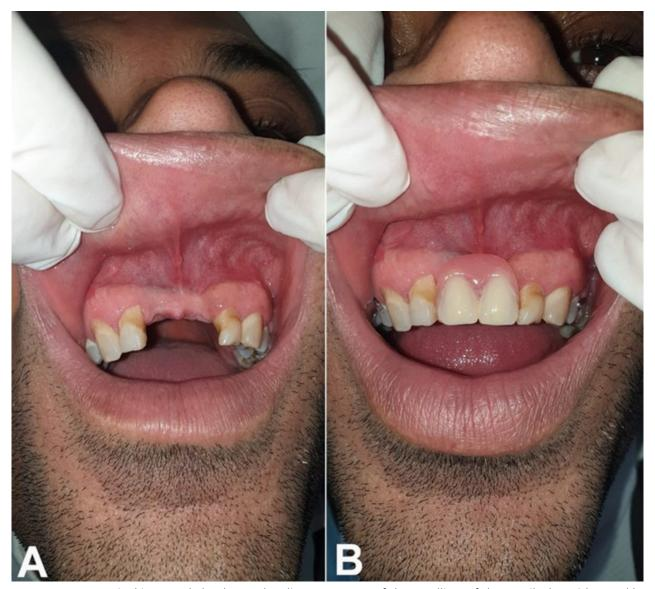

Figure 7. A - Post-surgical intraoral check-up: the disappearance of the swelling of the vestibule, with good healing of the surgical site; **B** - Placement of a removable partial denture.

DISCUSSION

As far as we know, 17 cases of oral RDD have been found in the literature without any other localization or adenopathy, and our case is the 18th, as shown in Table 1. Women were more affected than men.

The patients' age range varied between 18 and 65 years. The maxilla was more affected than the mandible, as in our case. The most frequent patients' complaint was pain and swelling, while others were asymptomatic, and the reason for consultation was dental mobility. Our patient's complaint was swelling in the upper lip.

Table 1. Characteristics of the 17 cases reported in the literature with oral RDD without nodes involvement

Ref	Sex/ age (y)	Location	Clinical features	Radiology	Treatment	Follow-up and recurrence
8	F/23	Mandible	Pain and swelling, submucosal mass	Destructive lytic and ill-defined osseous lesion	Excision	NA
9	F/46	Maxilla	Pain, non-healing extraction site	Expansile osteolytic process; Cortical and tuberosity resorption; involving maxillary sinus	NA	NA
9	F/26	Mandible	Pain, and mobility	Multiple irregular osteolytic foci; tooth extruded and its roots showed reduced bone support.		
9	M/26	Mandible	Nothing to report	Radiolucent lesion; cortical thinning with no significant bone expansion.		
9	F/38	Mandible	gingival mass	Well-demarcated expansile mass; Buccal and lingual cortical destruction	NA	NA
10	F/46	Maxillary ethmoid sinuses	Bilateral proptosis, sinusitis, saddle nose	NA	Excision	NA
10	F/47	Mandible	Swelling	NA	Excision	NA
11	F/44	Maxilla Nasal cavity	Pain and Swelling	NA	Excision Steroids	14 months No recurrence
12	F/29	Maxilla	Pain and swelling	NA	None	16 months Persistent disease
13	M/18	Maxilla	NA	NA	None	35 months Persistent disease
14	F/29	Maxilla	Pain and Swelling, submucosal mass	Destructive, lytic, and ill-defined osseous lesion; infiltrates in the maxillary sinus; soft tissue mass involving the maxillary sinus.	Excision	16 months No recurrence
15	M/12	Mandible	Pain, Swelling, vestibular edema, tenderness to percussion; rapid lesion progression	Extensive bone destruction	Partial mandibulectomy	2 years no recurrence
16	F/65	Maxilla	Reddish macule, telangiectasia, Nodular, sessile, lesion softened to palpation		Steroids	Monthly follow-up
17	F/32	Mandible	Pain and swelling, of 3 X 2 cm; and dental mobility. Dysphagia;	Well-circumscribed radiolucent lesion; mild, irregular external resorption of dental root was noted	Excision	13 months No recurrence
18	F/47	Maxilla	Dental mobility	Irregular region of bone loss with soft tissue density filling the region of the osseous defect; direct communication with the maxillary sinus.		
19	F/56	Maxilla	Pain and hard palate swelling involving the right genian region	NA	NA	NA
20	F/39	Maxilla	Pain and teeth mobility	Diffuse osteolytic image with destruction of the alveolar bone; the teeth had lost their bone support; distraction of cortical bone without the expansion of both the buccal and the palatal cortical plates; polypoid lesions and mucosal thickening of maxillary sinuses.	Steroids	5 years; Persistent disease

F: Female; M: Male; NA: Not available; y: years.

Contrary to the literature, where patients presented with general symptoms, all patients with isolated oral RDD showed no fever, malaise, weight loss, or nasal obstruction. The clinical aspect of oral Rosai-Dorfman disease was not well described in the literature, with only the article by Alencar et al., ¹⁶ describing this lesion as a nodular, sessile, well-demarcated lesion of normal coloration and soft to palpation, associated with a reddish macule of irregular contour. This is an aspect that closely resembles the clinical aspect of our patient. Some patients had no clinical lesions, showing only tooth mobility or delayed healing of an extraction site.

Concerning complementary examinations, all authors found no disorders in serological, hematological, and biochemical tests, unlike our patient, who presented with leukocytosis. Radiologically, all patients presented with poorly limited osteolytic lesions, destroying the cortices without expansion and extending to adjacent structures. When this lesion was related to the teeth, it resulted in a "floating tooth" appearance or caused resorption of the tooth roots.

The most commonly adopted treatment was surgical excision of the lesion, with no recurrence in all cases. The treating physicians who used only steroids noted a regression of the lesion; however, without complete remission. There is only one article,¹¹ where the author prescribed steroids to the patient to reduce the size of the lesion before surgery, similar to our therapeutic strategy.

The Rosai-Dorfman disease affects all age groups, with a mean age of 20.6 years at onset.^{5,7,18,21} A literature review by Petrovic et al.,²² comprising 600 cases of RDD, showed that 81% were diagnosed in the first and second decades of life. This disease displays a preference for males, and most patients are of African-American descent.

About 87% of patients have cervical adenopathy, but it is known that RDD can also occur in other nodes, such as mediastinal, pulmonary hilar, retroperitoneal, axillary, and inguinal nodes.²¹

More than half of patients with lymph node involvement in RDD also demonstrate extranodal disease, with 75% of these being in the head and neck.^{3,5,7,18} The extranodal disease includes 73% in the upper respiratory tract, 50% in orbit, and 25% in salivary glands.^{3,5,18} The extranodal disease can be the initial and the only manifestation. 5 Primary involvement of the oral cavity without any other nodal/extranodal manifestations, similar to our patient, is sporadic.

The exact etiology of RDD is still unclear, but it is thought to be of genetic origin, an altered immune response, or an unidentified infectious agent, such as Herpes human virus 6, Epstein-Barr virus, parvovirus B19 (erythrovirus), zoster virus, cytomegalovirus, Brucella spp, and Klebsiella spp. In our case, no viral workup was carried out.^{7,21-23}

In 85% of cases, patients with RDD are healthy, without significant symptomatology. The most common symptoms in patients with head and neck localization are fever, malaise, weight loss, nasal obstruction, rhinitis, epistaxis, anemia, leukocytosis and neutrophilia, polyclonal hypergammaglobulinemia, raised erythrocyte sedimentation rate.

Our patient presents only a leukocytosis and weight loss. 3,5,18,21

The described clinical and radiological signs of oral involvement by RDD are nonspecific. However, some radiological signs are noted in bone involvement, as well-defined or poorly circumscribed radiolucencies, like in our case, Mixed radiolucent and radiopaque or sclerotic lesions with local destruction and extension into the adjacent soft tissues have also been described.

The histologic findings of all the cases are similar. The lesion is characterized by the proliferation of non-neoplastic histiocytes, often containing phagocytosed lymphocytes, described as lymphophagocytosis or emperipolesis, characteristic of RDD. This phenomenon is seen in both nodal and extranodal disease but is less conspicuous in extranodal lesions. At the lymph nodes, the proliferation of large histiocytes causes pronounced sinusoidal dilation and lymph node expansion. In extranodal sites, with no sinuses, the histiocytes form aggregates that resemble dilated sinuses. Other than the aforementioned cells, the presence of plasma cells and rare eosinophils are frequent. Individual cells had bland-appearing, large, round, or oval nuclei, prominent nucleoli, abundant granular, and eosinophilic staining cytoplasm, sometimes vacuolated. Varying degrees of stromal fibrosis can be observed in extranodal cases. Special stains failed to reveal any bacterial, acid-fast, or fungal organisms. By immunohistochemistry, RDD usually imparts a typical variegated dark-and-lightstained appearance. Aside from the cardinal feature of S-100 protein–positive histiocytes with emperipolesis, histiocytes are strongly positive for CD68 and negative for CD1a.5,6,18,22,23

The differential diagnosis of RDD is broad. It involves diseases known to have lymphadenopathies, such as tuberculosis, granulomatosis with polyangiitis, sarcoidosis, Gaucher disease, and melanoma. Identifying RDD at an extranodal site as an oral cavity without lymphadenopathy or other extranodal location leads to suspicion of different diagnoses, including Langerhans cell histiocytosis (LCH), Küttner tumor, malignant histiocytosis, Hodgkin disease, and metastatic carcinoma. The most common differential diagnosis is LCH, which shows almost the same immunohistochemical feature of S-100 protein and CD68 positivity, with the only exception of CD1a positivity of foamy histiocytes in LCH, but not in RDD, and ultrastructurally, LCH reveals characteristic rod-like Birbeck granules.^{5-7,18,22}

The rarity of the disease makes the understanding of its treatment difficult. Various methods for RDD treatment are available. Treatment is not necessary in most cases. Spontaneous regression may occur, and follow-up may be adequate for asymptomatic patients who do not have involvement of vital organs. The major indication for surgery other than a biopsy is life-or function-threatening obstruction. Further options include imatinib, interferon, acitretin, thalidomide, isotretinoin, dapsone, methotrexate, rituximab, liquid nitrogen, chemotherapy, and radiotherapy. 6, 7 Reports of chemotherapy and steroids for RDD are scarce and show variable results. Nevertheless, surgery remains the most effective and definitive treatment of RDD, especially when bone involvement exists.²²

CONCLUSION

Although in the literature, the clinical and radiological aspect of isolated oral RDD remains poorly studied and rare, similarities with what has been published have been found. However, there is no standardized protocol for the treatment of this disease. We have adopted the combination of medical treatment to reduce the size and extent of the lesion and surgical treatment to eliminate the entire lesion.

INFORMED CONSENT

Written informed consent was obtained from the patient to publish this report in accordance with the journal's patient consent policy.

REFERENCES

- 1. Bruce-Brand C, Schneider JW, Schubert P. Rosai-Dorfman disease: an overview. J Clin Pathol. 2020;73(11):697-705. http://dx.doi.org/10.1136/jclinpath-2020-206733. PMid:32591351.
- Hamza A, Zhang Z, Al-Khafaji B. Solitary extranodal rosaidorfman disease of the mandible: an exceedingly rare presentation. Autops Case Rep. 2018;8(3):e2018036. http://dx.doi.org/10.4322/acr.2018.036. PMid:30101140.
- 3. Güven G, Ilgan S, Altun C, Gerek M, Gunhan O. Rosai–Dorfman disease of the parotid and submandibular glands: salivary gland scintigraphy and oral findings in two siblings. Dentomaxillofac Radiol. 2007;36(7):428-33. http://dx.doi.org/10.1259/dmfr/39858276. PMid:17881605.
- Yaman B, Cerit L, Kemal HS, Usalp S, Duygu H. Unusual involvement of right ventricle in patient with Rosai– Dorfman disease. Anatol J Cardiol. 2019;22(5):271. http://dx.doi.org/10.14744/AnatolJCardiol.2019.04608.
- Chen TD, Lee LY. Rosai-dorfman disease presenting in the parotid gland with features of IgG4-related sclerosing disease. Arch Otolaryngol Neck Surg. 2011;137(7):705-8. http://dx.doi.org/10.1001/archoto.2011.52. PMid:21502465.
- Goodnight JW, Wang MB, Sercarz JA, Fu YS. Extranodal rosai-dorfman disease of the head and neck. Laryngoscope. 1996;106(3):253-6. http://dx.doi.org/10.1097/00005537-199603000-00002. PMid:8614184.
- Kasper HU, Hegenbarth V, Buhtz P. Rhinoscleroma associated with Rosai-Dorfman reaction of regional lymph nodes. Pathol Int. 2004;54(2):101-4. http://dx.doi. org/10.1111/j.1440-1827.2004.01597.x. PMid:14720140.
- 8. Tekin U, Tüz HH, Günhan Ö. Reconstruction of a patient with rosai-dorfman disease using ramus graft and osseointegrated implants: a case report. J Oral Implantol. 2012;38(1):79-83. http://dx.doi.org/10.1563/AAID-JOI-D-10-00056.1. PMid:20553156.
- Ojha J, Rawal YB, Hornick JL, et al. Extra nodal rosaidorfman disease originating in the nasal and paranasal complex and gnathic bones: a systematic analysis of seven cases and review of literature. Head Neck Pathol. 2020;14(2):442-53. http://dx.doi.org/10.1007/s12105-019-01056-8. PMid:31368076.
- Wenig BM, Abbondanzo SL, Childers EL, Kapadia SB, Heffner DR. Extranodal sinus histiocytosis with massive lymphadenopathy (Rosai-Dorfman disease) of the head and neck. Hum Pathol. 1993;24(5):483-92. http://dx.doi. org/10.1016/0046-8177(93)90160-I. PMid:8491488.
- 11. Kademani D, Patel SG, Prasad ML, Huvos AG, Shah JP. Intraoral presentation of Rosai-Dorfman disease: a case report and review of the literature. Oral Surg Oral Med Oral Pathol Oral Radiol Endod. 2002;93(6):699-704. http://dx.doi.org/10.1067/moe.2002.123495. PMid:12142877.

- 12. Keskin A, Genç F, Günhan OJ. Rosai-Dorfman disease involving maxilla: a case report. J Oral Maxillofac Surg. 2007;65(12):2563-8. http://dx.doi.org/10.1016/j.joms.2006.10.003. PMid:18022485.
- Demicco EG, Rosenberg AE, Björnsson J, Rybak LD, Unni KK, Nielsen GP. Primary rosai-dorfman disease of bone: a clinicopathologic study of 15 cases. Am J Surg Pathol. 2010;34(9):1324-33. http://dx.doi.org/10.1097/ PAS.0b013e3181ea50b2. PMid:20679880.
- 14. Keskin A, Genç F, Günhan Ö. Rosai-dorfman disease involving maxilla: a case report. J Oral Maxillofac Surg. 2007;65(12):2563-8. http://dx.doi.org/10.1016/j.joms.2006.10.003. PMid:18022485.
- 15. Koslovsky DA, Alfi DM, Pradhan JS, Philipone EM, Kelsch RD, Bastidas JA. Oral cavity rosai-dorfman disease without lymphadenopathy: a case series from two institutions within the metropolitan new york area. J Oral Maxillofac Surg. 2012;70(9):e75. http://dx.doi.org/10.1016/j.joms.2012.06.112.
- 16. Alencar FSL, Soares ÁC, Stahel-Lage LF, Menezes Pontes JR. Oral signs in a patient with undiagnosed rosai-dorfman disease: a case report. Oral Surg Oral Med Oral Pathol Oral Radiol. 2020;129(1):e93. http://dx.doi.org/10.1016/j.oooo.2019.06.388.
- 17. Alawi F, Robinson B, Carrasco L. Rosai-Dorfman disease of the mandible. Oral Surg Oral Med Oral Pathol Oral Radiol Endodontology. 2006;102(4):506-12. http://dx.doi.org/10.1016/j.tripleo.2005.10.071. PMid:16997119.

- Ojha J, McIlwain R, Said-Al Naief N. A large radiolucent lesion of the posterior maxilla. Oral Surg Oral Med Oral Pathol Oral Radiol Endodontology. 2010;110(4):423-9. http://dx.doi.org/10.1016/j.tripleo.2010.05.071. PMid:20868993.
- Dickson-González SM, Rodríguez-Morales AJ, Jiménez L, et al. Maxillofacial Rosai–Dorfman disease in a newly diagnosed HIV-infected patient. Int J Infect Dis. 2008;12(2):219-21. http://dx.doi.org/10.1016/j.ijid.2007.05.006. PMid:17714970.
- 20. Miniello TG, Araujo JP, Sugaya NN, Elias FM, Almeida OPD, Alves FA. Rosai-Dorfman disease affecting the maxilla. Autops Case Rep. 2016;6(4):49-55. http://dx.doi.org/10.4322/acr.2016.057. PMid:28210574.
- 21. Kaltman JM, Best SP, McClure SA. Sinus histiocytosis with massive lymphadenopathy Rosai-Dorfman disease: a unique case presentation. Oral Surg Oral Med Oral Pathol Oral Radiol Endod. 2011;112(6):e124-6. http://dx.doi.org/10.1016/j.tripleo.2011.06.018. PMid:21906971.
- 22. Petrovic D, Mihailovic D, Petrovic S, et al. Asymptomatic flow of Rosai-Dorfman disease. Vojnosanit Pregl. 2014;71(8):780-3. http://dx.doi.org/10.2298/VSP1408780P. PMid:25181840.
- 23. American Society for Dermatologic Surgery. Successful treatment of cutaneous rosai–dorfman disease with pulsed dye laser. Dermatol Surg. 2019;00:1-3.

This study was carried out at the University Clinic of Dental Medicine, Oral Surgery Department, Monastir, Tunisia.

Authors' contributions: Abir Charfeddine wrote the article. Mounir Omami was involved in the writing and editing of the article. Marwa Garma followed up with the patient and wrote the article. Ahlem Bellalah was in charge of the anatomopathological examination. Sameh Sioud and Jamil Selmi reviewed the article.

Ethics Statement: A consent was signed by the patient before starting the treatment, including the authorization to the use pictures and data for the publication of an article.

Conflict of interest: None.

Financial support: None.

Submitted on: May 1st, 2023 **Accepted on:** November 8th, 2023

Correspondence

Charfeddine Abir University Clinic of Dental Medicine, Oral Surgery Department 5000, Monastir, Monastir, Tunisia Phone: +216 25821827 charfeddine.abir@yahoo.fr