

Article / Clinical Case Report

Perianal Langerhans cell histiocytosis: a rare presentation in an adult male

Asmaa Gaber Abdou^a, Doha MaherTaie^b

How to cite: Abdou AG, Taie DM. Perianal Langerhans cell histiocytosis: a rare presentation in an adult male. Autops Case Rep [Internet]. 2017;7(3):38-43. http://dx.doi.org/10.4322/acr.2017.028

ABSTRACT

Langerhans cell histiocytosis (LCH) is a rare disease characterized by a proliferation of cells that show immunophenotypic and ultrastructural similarities with antigen-presenting Langerhans cells of mucosal sites and skin. LCH in adults is rare, and there are still many undiagnosed/misdiagnosed patients. We describe LCH involvement of the perianal region of a 33-year-old male with a previous history of diabetes insipidus. The differential diagnosis and all the reported cases of LCH of the perianal skin involvement since its description in 1984 till 2016 are discussed. LCH should be considered in the differential diagnosis of perianal ulceration, especially in young patients where topical drug treatment has failed. The history of previous central diabetes insipidus of unknown etiology demands imaging studies in order to rule out central involvement of the disease.

Keywords

Histiocytosis, Langerhans-Cell, Adult, Skin Diseases

INTRODUCTION

Langerhans cell histiocytosis (LCH) is a rare disease characterized by a proliferation of cells that show immunophenotypic and ultrastructural similarities with antigen-presenting Langerhans cells of mucosal sites and skin.¹ The clinical presentation of LCH is heterogeneous, ranging from mild disease with self-healing solitary lesions to multisystem disease with fatal dissemination. Localized disease, defined as single-system LCH (SS-LCH), most commonly affects the bone, skin, or lymph nodes; and, unlike multisystem disease, has a high rate of both spontaneous remission and favorable outcome (low-risk disease). In contrast to childhood LCH, the most common organ involved in adults is the lung, followed by bone and skin.² The skin lesions vary and may appear as scaly, greasy rashes; small, erythematous papules; red or purple nodules, ulcerations, and abscesses.³⁻⁵ The cutaneous lesion may be the sole manifestation of LCH.⁶ The histopathology of the lesions is characterized by the presence of LCH cells that are 12–15 µm in diameter with abundant eosinophilic cytoplasm. The nuclei of LCH cells are irregular with prominent folds and grooves, fine chromatin, and indistinct nucleoli.¹ Background eosinophils, lymphocytes, histiocytes, and neutrophils are often present in variable quantities.¹ LCH typically showed CD1a, S100 protein, and langerin expression.

^b Menoufia University, Liver Institute. Shebein Elkom, Menoufia, Egypt.



Autopsy and Case Reports. ISSN 2236-1960. Copyright © 2017. This is an Open Access article distributed under the terms of the Creative Commons Attribution Non-Commercial License, which permits unrestricted non-commercial use, distribution, and reproduction in any medium provided the article is properly cited.

^a Menoufia University, Faculty of Medicine, Pathology Department. Shebein Elkom, Menoufia, Egypt.

CASE REPORT

A 33-year-old male attended the medical consultation complaining of a painful perianal lesion over the last 18 months. Previous therapeutic attempts, including different antibiotics orally or topically administered, and topical steroids failed to result in a cure. The patient had a history of central diabetes insipidus 4 years ago, the etiology of which has remained unknown. The diagnosis of diabetes insipidus was based on clinical grounds as imaging studies were not available. The symptoms presented as thirst, polyuria (diluted urine), antidiuretic hormone defect, and a favorable response to desmopressin. On examination, the surgeon reported a perianal ulcerative plaque with necrotic floor and raised edges

that was oozing pus. A biopsy was taken. The ulcer was single and measured 2.0 \times 2.0 cm with irregular outlines. A histopathological examination of the lesion showed a partially ulcerated epidermal covering, and the underlying dermis was infiltrated by sheets of dyscohesive round cells with reniform nuclei and nuclear infolding (Figure 1A-C). The background showed eosinophils, lymphocytes, and plasma cells. These dyscohesive cells were negative for pan-cytokeratin (CK), and leucocytic common antigen (LCA) (Figure 1D) with diffuse positivity for CD1a (Figure 2A), S100 protein (Figure 2B), and langerin. The histological (morphology and immunohistochemical profile) examination was consistent with LCH of the perianal region.

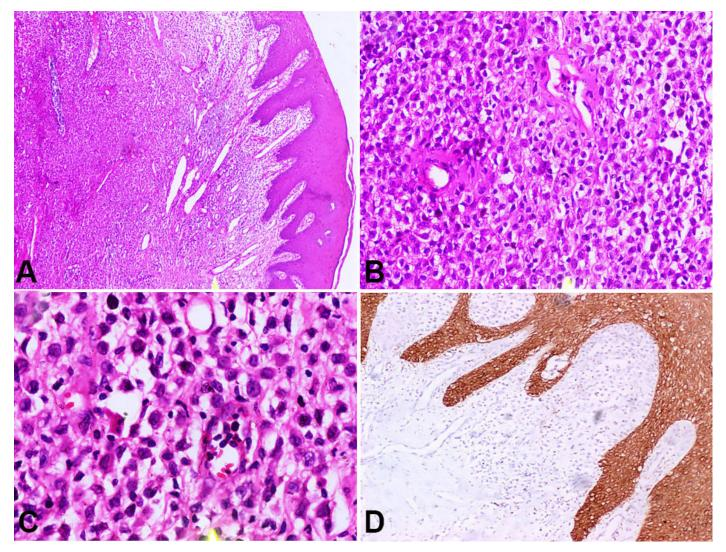

Figure 1. Photomicrography of the biopsy specimen. A – Normal epidermal covering with underlying dermal infiltration by sheets of dyscohesive round cells (H&E, 40X); **B** and **C** – The individual cell infiltrate showed reniform vesicular nuclei and visible nucleoli (H&E, 200X and 400X, respectively); **D** – The infiltrate was negative for cytokeratin with positive staining of epidermis as an internal control (200X).

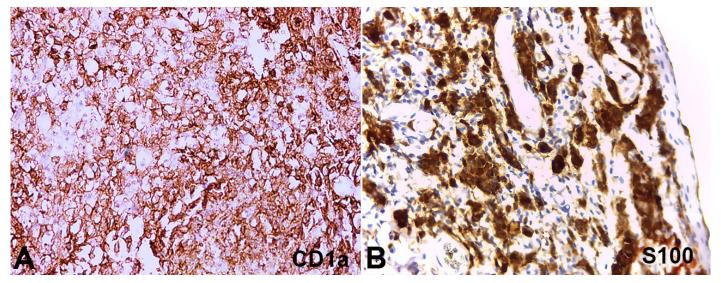

Figure 2. Photomicrography of the biopsy specimen. **A** – Diffuse membranous expression of CD1a (200X); **B** – Diffuse cytoplasmic and nuclear expression of S100 protein (200X).

The study was approved by the Research Ethical Committee of Menoufia University, and the patient signed a written consent regarding the publication of this case report.

DISCUSSION

The diagnosis of LCH was based on the typical histological features and diffuse positivity for CD1a, S100 protein, and langerin. The current investigated case affected an adult male, which, regarding his age, was quite unusual since LCH mostly involves children aged 1–4 years. The disease is more common in males with a male-to-female ratio of 2:1.7 LCH involving the perianal skin is rare. Searching the databases PubMed and Google using the keywords LCH and perianal lesion during the period between 1984 and 2016, we retrieved 16 cases reported in the English literature (Table 1).6,8-22 In this review, only one patient was a woman.²² The age range varied between 14 months and 70 years.^{13,15,22} Perianal affection was the only presentation of the disease without systemic involvement in two cases, which were similar to our case.^{6,17} In contrast, besides the perianal involvement, bone,^{8,10-22} liver,¹⁹ and lung^{9,18,19} were concomitantly affected by the disease.

The prognosis of LCH varies according to the type of the disease. Localized types present a better prognosis compared with multi-organ system involvement.¹² Our patient was an apparently healthy man with no evidence of recurrence or systemic involvement till the last follow-up. However, he was previously diagnosed with diabetes inspidus, which was also reported in other studies^{9,12,17,21} as a manifestation of LCH in the pituitary gland. Histiocytic infiltrate of the pituitary gland is responsible for the development of diabetes inspidus in different histiocytic disorders, including LCH.²³

Intertriginous and seborrheic areas, such as those behind the ears, the armpits, and scalp, are the most common sites of the skin involved in LCH, which present as pruritic skin lesions similar to seborrheic dermatitis. Acute forms may present as hemorrhagic or even necrotizing plaques in addition to painful, pruritic, scaly, or erosive lesions.⁶

The affection of perianal region clinically may mimic condyloma accuminata or lata, and the differential diagnosis at microscopy should consider lymphoma, signet ring carcinoma, and melanoma, which could be excluded by the immunohistochemical markers. The definitive diagnosis is confirmed by diffuse positivity for CD1a, S100 protein, and langerin (CD 207). The diffuse positivity for S100 protein and langerin expression²⁴ excluded the diagnosis of indeterminate cell histiocytosis (ICH), which shares many features with LCH, including CD1a positivity. A lack of Birbeck granules by electron microscopy is another characteristic feature of ICH that discriminates it from LCH. Biopsies are generally undertaken due to the failure of repeated topical therapeutic attempts.

Study	Age	Sex	Other areas involvement	Treatment
Cavender and Bennet ⁸	2.5 y	Μ	Frontoparietal bone	NA
Bank and Christensen ⁹	18 y	Μ	DI, Bilateral pneumothorax	NA
Moroz et al. ¹⁰	33 m	Μ	Alveolar bone and gingiva	Prednisone and methotrexate, vinblastine
Kader et al. ¹¹	4 y	Μ	Multiple skull lesions Right scapula	Prednisone and methotrexate
Foster et al. ¹²	19 y	Μ	Anterior cranial fossa, DI	Prednisolone, vincristine, mercaptopurine
Usmani et al. ¹³	14 m	Μ	Bone affection of forehead	NA
Sabri et al.14	З у	Μ	Gingiva and stomach	Prednisone, vinblastine, 6-mercaptopurine
Field et al. ¹⁵	70 y	Μ	Left tibia	Potassium permanganate and corticosteroid
Mango et al. ¹⁶	34 y	Μ	NA	Triamcinolone and thalidomide
Oguzkurt et al. ¹⁷	З у	Μ	Central DI	Prednisolone and vinblastine
Mittal et al. ¹⁸	45 y	Μ	Bone and lung	Nitrogen mustard Topical and systemic corticosteroids Topical pentostatin Abdominoperineal resection of the rectum
Akbayram et al. ¹⁹	16 m	Μ	Liver lung bone	NA
Tinsa et al.20	2у	Μ	Scalp	Prednisone and vinblastine
Shakoei et al. ⁶	20 y	Μ	none	thalidomide
Kanik et al. ²¹	10 y	Μ	left mandibular ramus, DI	Systemic corticosteroid and vinblastine
Dere et al. ²²	45 y	F	Femur and tibia	Methotrexate
The present study	33 y	M	None None $m = months: NA = not av$	Methotrexate

Table 1. Reported cases of perianal involvement in Langerhans-cell histiocytosis (English literature)

DI = diabetes insipidus; F = female; M = male; m = months; NA = not available; y = years.

Most of the reported cases were in remission after the use of vincristine,¹² vinblastine,^{10,17,20,21} prednisolone, and methotrexate^{10,22}; the latter was used in our case. Aggressive therapy, such as an abdominoperineal resection of the rectum and colostomy was also reported.¹⁸

CONCLUSIONS

LCH should be considered in the differential diagnosis of perianal ulceration, especially in young patients following the failure of the topical treatment. The history of central diabetes insipidus of unknown etiology requires long follow-up and awareness of the possibility of the appearance of LCH elsewhere in the body.

REFERENCES

 Harmon CM, Brown N. Langerhans cell histiocytosis: a clinicopathologic review and molecular pathogenetic update. Arch Pathol Lab Med. 2015;139(10):1211-4. PMid:26414464. http://dx.doi.org/10.5858/arpa.2015-0199-RA.

- Weitzman S, Egeler RM. Histiocytic disorders of children and adults: introduction to the problem, overview, historical perspective and epidemiology. In: Weitzman S, Egeler RM, editors. Histiocytic disorders of children and adults. Cambridge: Cambridge University Press 2005. p. 1-13. http://dx.doi.org/10.1017/ CBO9780511545252.002.
- Donadieu J, Egeler RM, Pritchard J. Langerhans cell histiocytosis: a clinical update. In: Weitzman S, Egeler RM, editors. Histiocytic disorders of children and adults. Cambridge: Cambridge University Press; 2005. p. 95-129.
- Ronceray L, Potschger U, Janka G, Gadner H, Minkov M. Pulmonary involvement in pediatric-onset multisystem Langerhans cell histiocytosis: effect on course and outcome. J Pediatr. 2012;161(1):129-33, 3. PMid:22284564. http:// dx.doi.org/10.1016/j.jpeds.2011.12.035.
- Murakami I, Matsushita M, Iwasaki T, et al. Interleukin-1 loop model for pathogenesis of Langerhans cell histiocytosis. Cell Commun Signal. 2015;13(1):13. PMid:25889448. http://dx.doi.org/10.1186/s12964-015-0092-z.
- Shakoei S, Shahidi-Dadras M, Saeedi M, Ayatollahi A. Langerhans cell histiocytosis: an uncommon presentation, successfully treated by thalidomide. Indian J Dermatol

Venereol Leprol. 2011;77(5):587-90. PMid:21860158. http://dx.doi.org/10.4103/0378-6323.84064.

- 7. Liu YH, Fan XH, Fang K. Langerhans' cell histiocytosis with multisysteminvolvement in an adult. Clin Exp Dermatol. 2007;32(6):765-8. PMid:17953644. http:// dx.doi.org/10.1111/j.1365-2230.2007.02467.x.
- Cavender PA, Bennett RG. Perianal eosinophilic granuloma resemblingcondylomalatum. Pediatr Dermatol. 1988;5(1):50-5. PMid:3380762. http://dx.doi. org/10.1111/j.1525-1470.1988.tb00884.x.
- Bank A, Christensen C. Unusual manifestation of Langerhans' cell histiocytosis. Acta Med Scand. 1988;223(5):479-80. PMid:3259788. http://dx.doi. org/10.1111/j.0954-6820.1988.tb15900.x.
- Moroz SP, Schroeder M, Trevenen CL, Cross H. Systemic histiocytosis: an unusual cause of perianal disease in a child. J Pediatr Gastroenterol Nutr. 1984;3(2):309-11. PMid:6707852. http://dx.doi.org/10.1097/00005176-198403000-00027.
- 11. Kader HA, Ruchelli E, Maller ES. Langerhans' cell histiocytosis with stool retention caused by a perianal mass. J Pediatr Gastroenterol Nutr. 1998;26(2):226-8. PMid:9481644. http://dx.doi.org/10.1097/00005176-199802000-00021.
- 12. Foster A, Epanoimeritakis M, Moorehead J. Langerhans cell histiocytosis of the perianal region. Ulster Med J. 2003;72(1):50-1. PMid:12868705.
- 13. Usmani GN, Westra SJ, Younes SA. 14 month-old boy with hepatomegaly, perianal lesions, and a bony lump on the forehead. N Engl J Med. 2003;348(17):1692-701. PMid:12711745. http://dx.doi.org/10.1056/NEJMcpc030006.
- Sabri M, Davie J, Orlando S, Di Lorenzo C, Ranganathan S. Gastrointestinal presentation of Langerhans cell histiocytosis in a child with perianal skin tags: a case report. J Pediatr Gastroenterol Nutr. 2004;39(5):564-6. PMid:15572902. http://dx.doi.org/10.1097/00005176-200411000-00023.
- 15. Field M, Inston N, Muzaffar S, Cruickshank N. Perianal Langerhans cell histiocytosis. Int J Colorectal Dis. 2007;22(9):1141-2. PMid:16703317. http://dx.doi. org/10.1007/s00384-006-0147-0.

- 16. Mango JCC, D'Almedia DG, Magalhaes JP, et al. Perianal Langerhans cell histiocytosis case report and review of literature. Rev Bras Coloproctol. 2007;27:1.
- Oguzkurt P, Sarialioglu F, Ezer SS, Ince E, Kayaselcuk F, Hicsonmez A. An uncommon presenting sign of Langerhans cell histiocytosis: focal perianal lesions without systemic involvement. J Pediatr Hematol Oncol. 2008;30(12):915-6. PMid:19131779. http://dx.doi. org/10.1097/MPH.0b013e31817e4b01.
- Mittal T, Davis MD, Lundell RB. Perianal Langerhans cell histiocytosis relieved by surgical excision. Br J Dermatol. 2009;160(1):213-5. PMid:19067696. http://dx.doi. org/10.1111/j.1365-2133.2008.08934.x.
- 19. Akbayram S, Akgun C, Ozen S, et al. A case of Langerhans cell histiocytosis with anal fistula. Kurume Med J. 2009;56(3-4):79-83. PMid:20505285. http://dx.doi. org/10.2739/kurumemedj.56.79.
- Tinsa F, Brini I, Kharfi M, Mrad K, Boussetta K, Bousnina S. Perianal presentation of Langerhans cell histiocytosis in children. Gastroenterol Clin Biol. 2010;34(1):95-7. PMid:19864102. http://dx.doi.org/10.1016/j.gcb.2009.06.016.
- 21. Kanik A, Elacik K, Yesiloglu S, Turker M, Helvaci M, Ozer E. An unusual presentation of Langerhans cell histiocytosis: perianal lesion. Paediatrics Today. 2014;10(1):43-6. http://dx.doi.org/10.5457/p2005-114.87.
- Dere Y, Şahin C, Çelik SY, İlhan Çelik Ö, Kara A, Doğan G. Perianal presentation of Langerhans cell histiocytosis. Zhonghua Pifuke Yixue Zazhi. 2016;2(2):99-101. http:// dx.doi.org/10.1016/j.dsi.2015.09.003.
- Marchand I, Barkaoui MA, Garel C, Polak M, Donadieu J. Writing Committee. Central diabetes insipidus as the inaugural manifestation of Langerhans cell histiocytosis: natural history and medical evaluation of 26 children and adolescents. J Clin Endocrinol Metab. 2011;96(9):E1352-60. PMid:21752883. http://dx.doi.org/10.1210/jc.2011-0513.
- 24. Zerbini MC, Sotto MN, Campos FP, et al. Indeterminate cell histiocytosis successfully treated with phototherapy. Autops Case Rep. 2016;6(2):33-8. PMid:27547741. http://dx.doi.org/10.4322/acr.2016.038.

Author contributions: The manuscript was produced, reviewed and approved by all of the authors collectively. Abdou AG reviewed the literature data, wrote the manuscript and was responsible for the submission. Taie DM provided the image documentation with the legends, and together with Dr. Abdou made the diagnosis and wrote the manuscript.

Conflict of interest: None

Financial support: None

Submitted on: June 4th, 2017 **Accepted on:** August 1st, 2017

Correspondence

Asmaa Gaber Abdou Pathology Department - Faculty of Medicine - Menoufia University Shebein Elkom/Menoufia – Egypt, 32511 Phone: +20 (48) 2281714 Asmaa_elsaidy@yahoo.com